

## What's Your Diagnosis?

### Signalment:

Species: Canine

Breed: English Bulldog

Sex: Spayed Female

Age: 3.5 years old

### Presenting complaint:

- diagnosed with a left sided basilar systolic heart murmur
- presented to rDVM with a two day history of polydypsia and anorexia.
- shaking episodes lasting 2-3 minutes and followed by a period of lethargy
- pale mucous membranes and dyspneic.
- Fluid pockets on ventrum

### Physical Examination

- Dyspnea
- Systolic blood pressure 60mmHg
- oxygen saturation 65%
- Fluid pockets on ventrum and distal extremities

### Hematology

#### CBC

- Neutrophilia
- Lymphopenia
- Monocytosis

#### CHEMISTRY

- Hyponatremia
- Hyperglycemia
- Azotemia

#### BLOOD GAS

- Metabolic acidosis
- Decreased oxygen saturation percentage

What are your initial radiographic impressions?



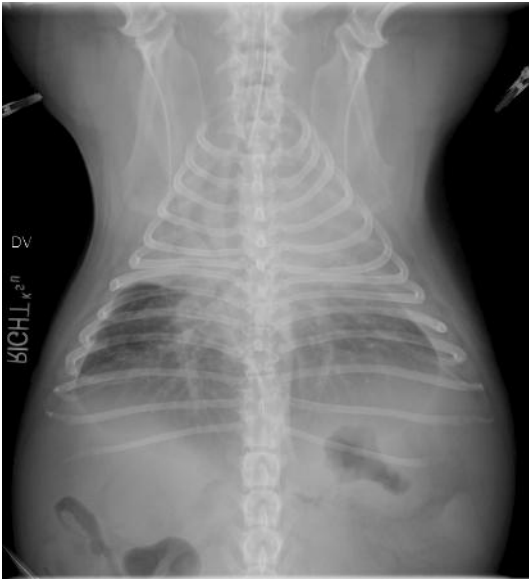

DV: Thorax



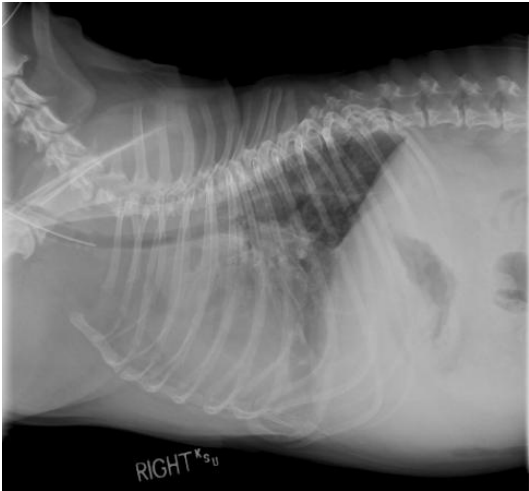

Right Lateral: Thorax